

Остеосинтез головки лучевой кости и проксимального отдела локтевой кости

Monteggia Fracture

Классификация



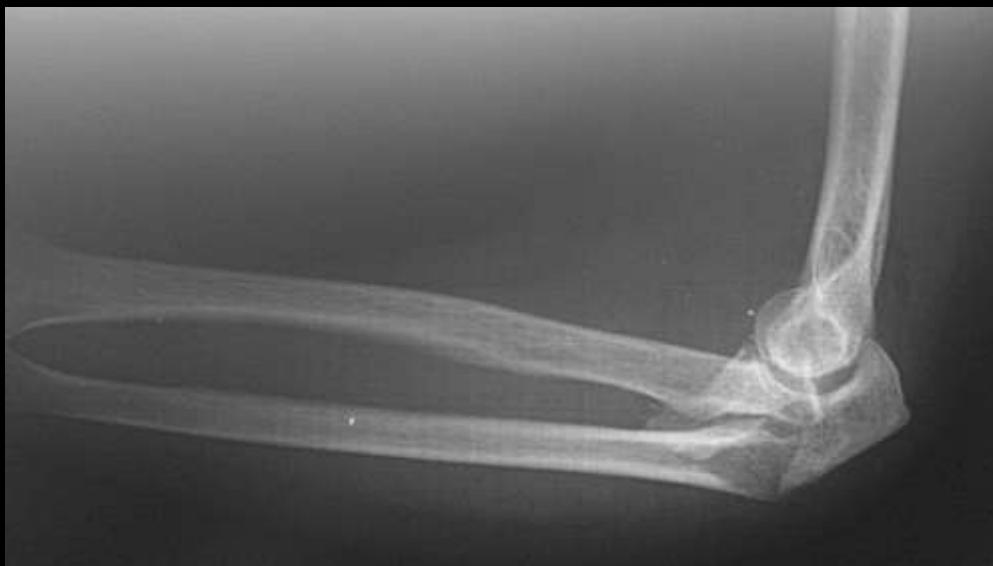

Bado type II lesion



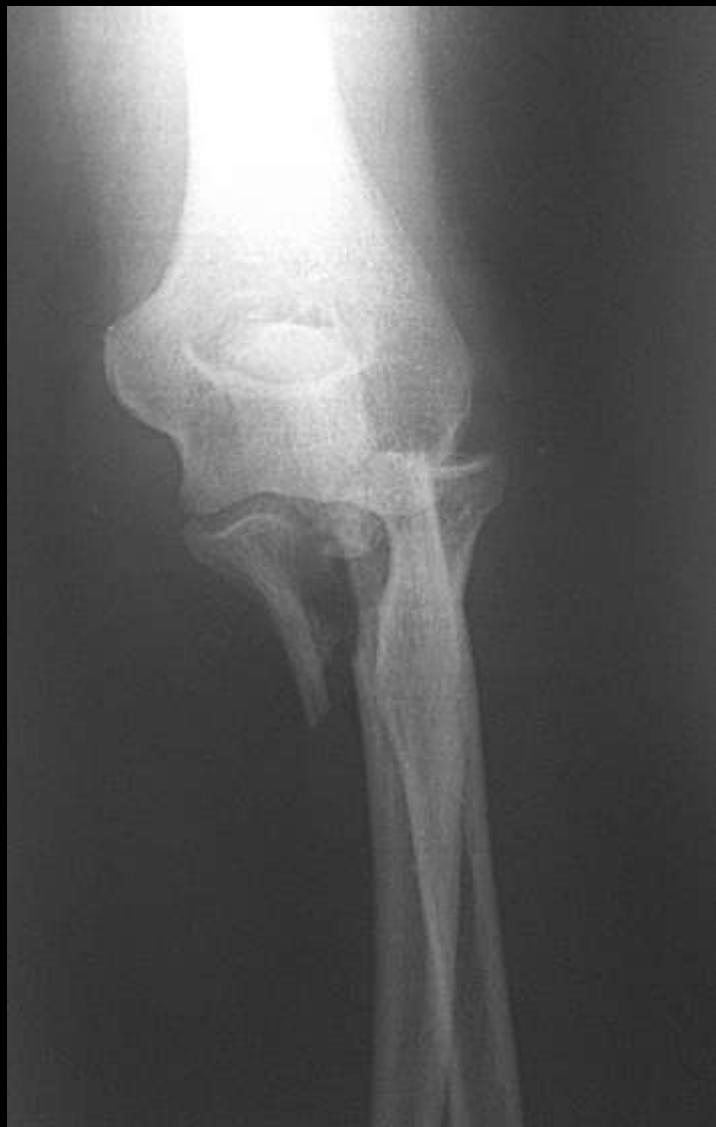

♀ 62 года/ падение на левый локоть











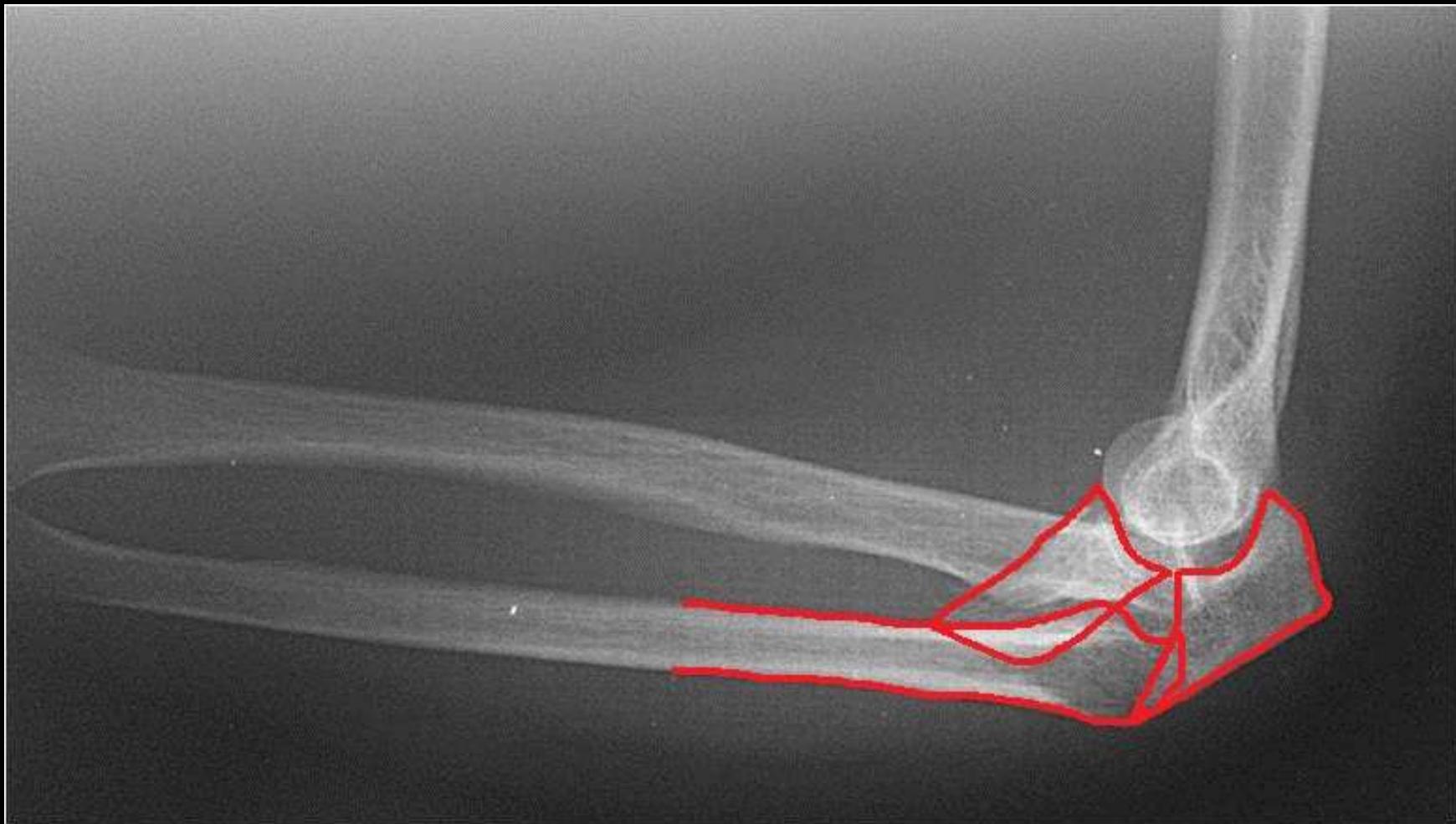

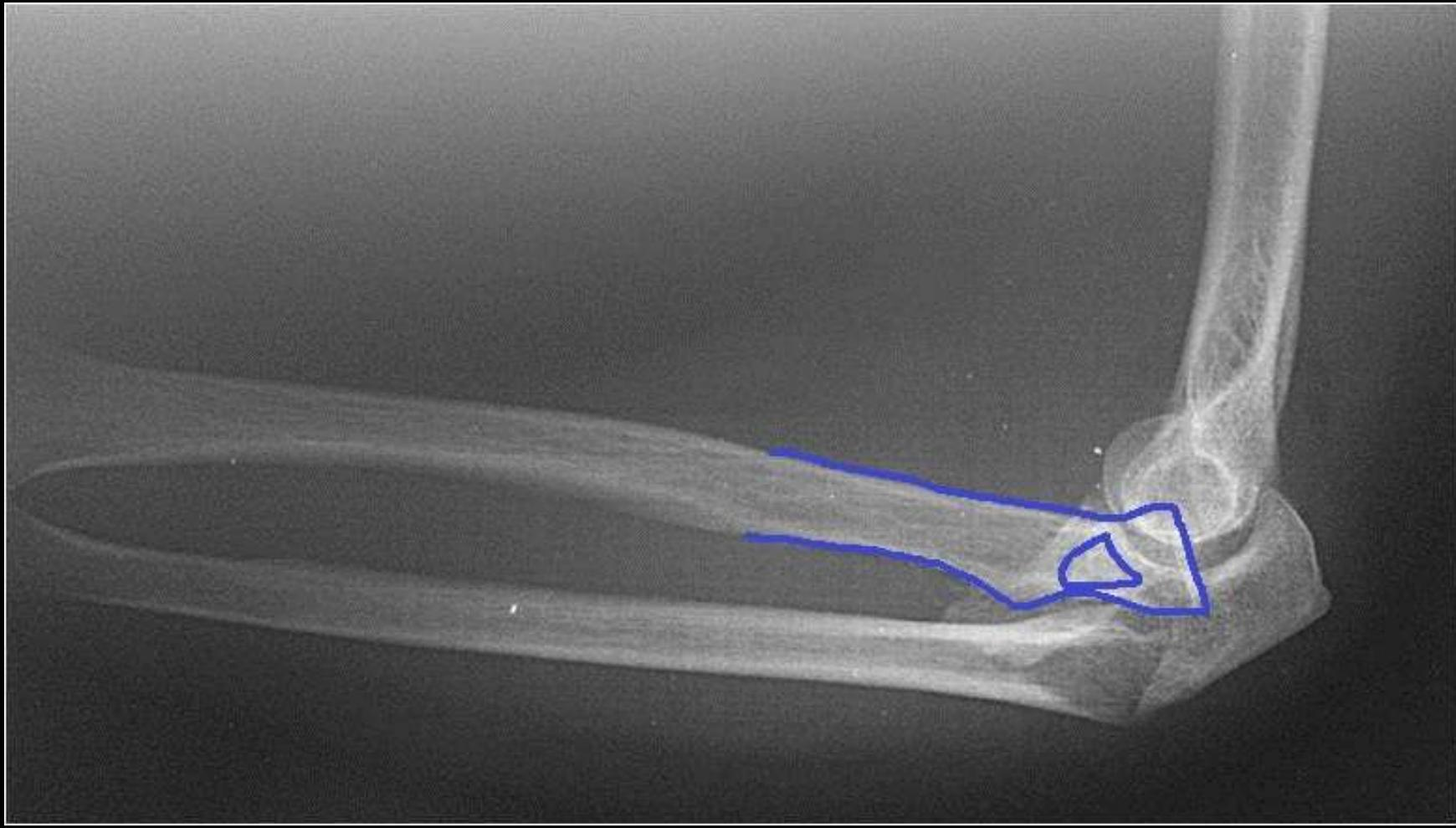

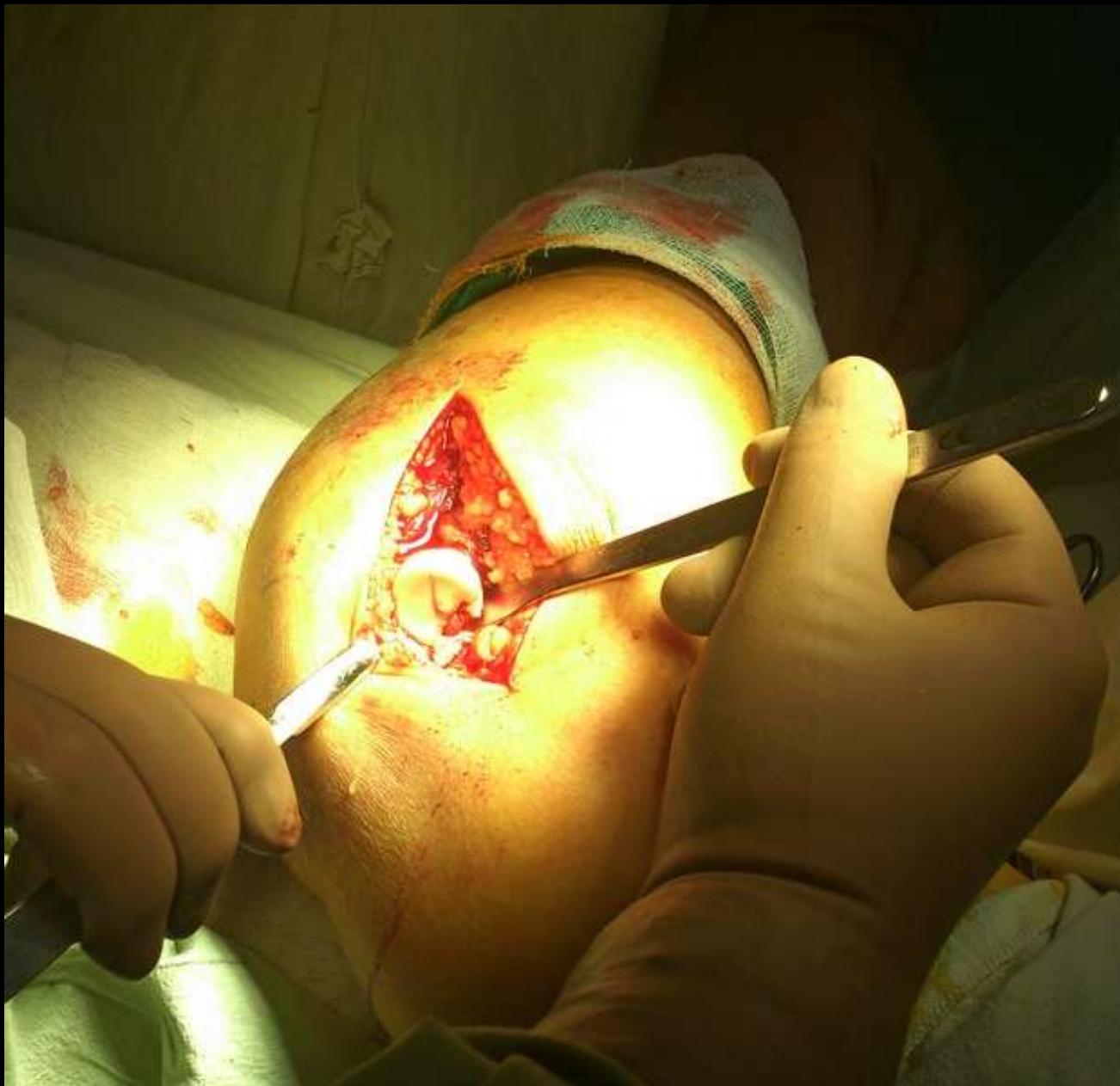

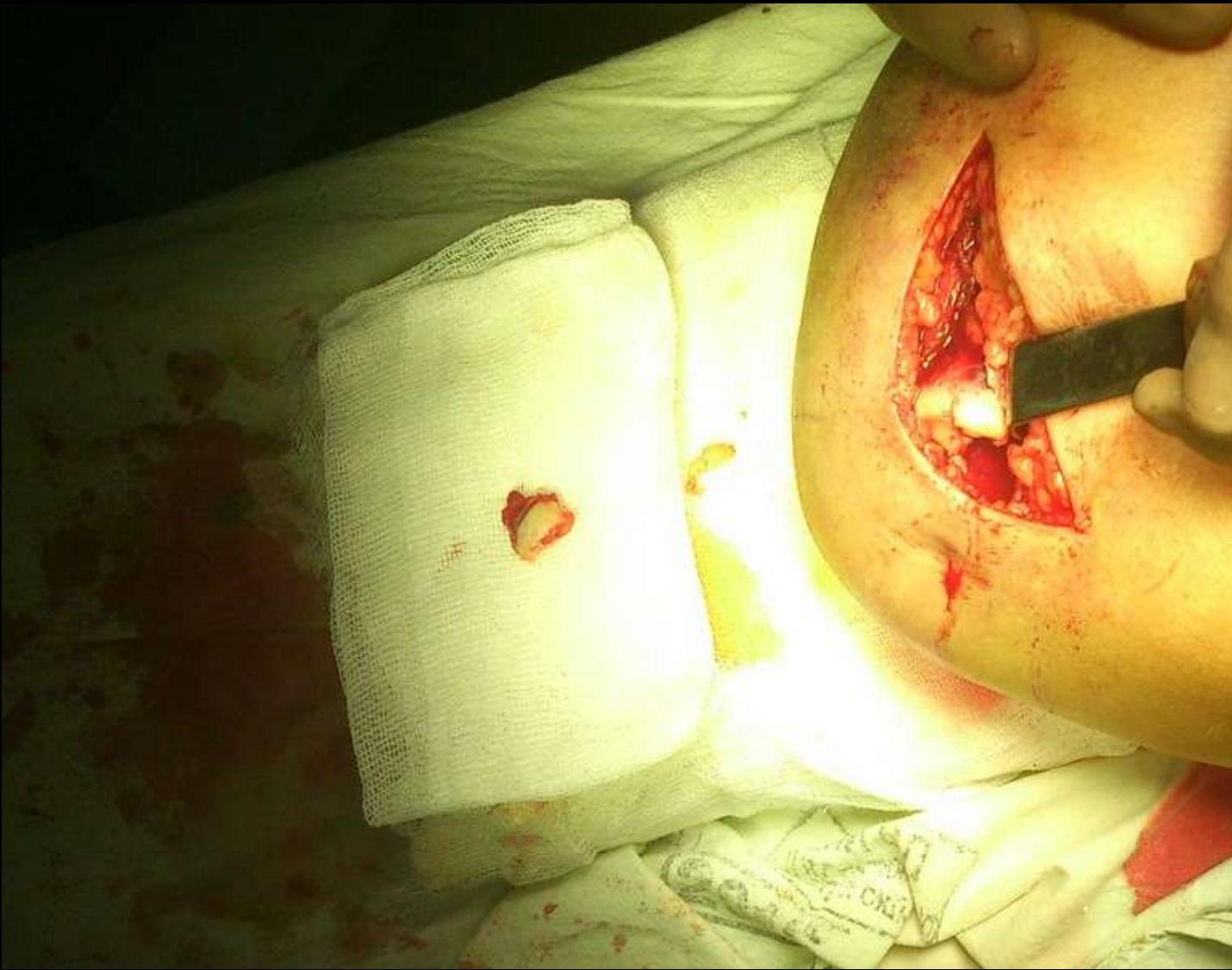

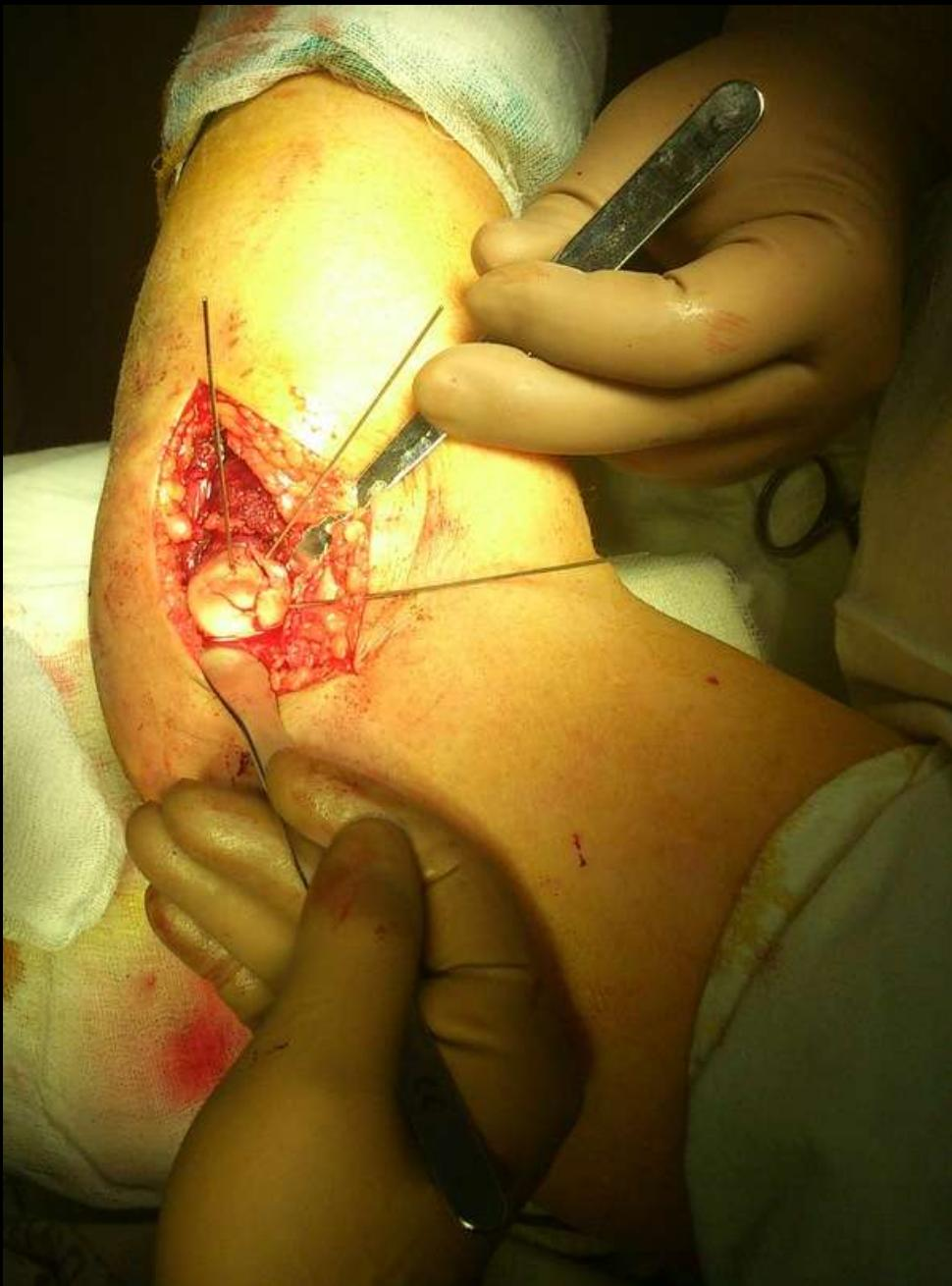

LCP Proximal Radius Plates 2.4.

Plates for radial head rim and for radial head neck address individual fracture patterns of the proximal radius.



 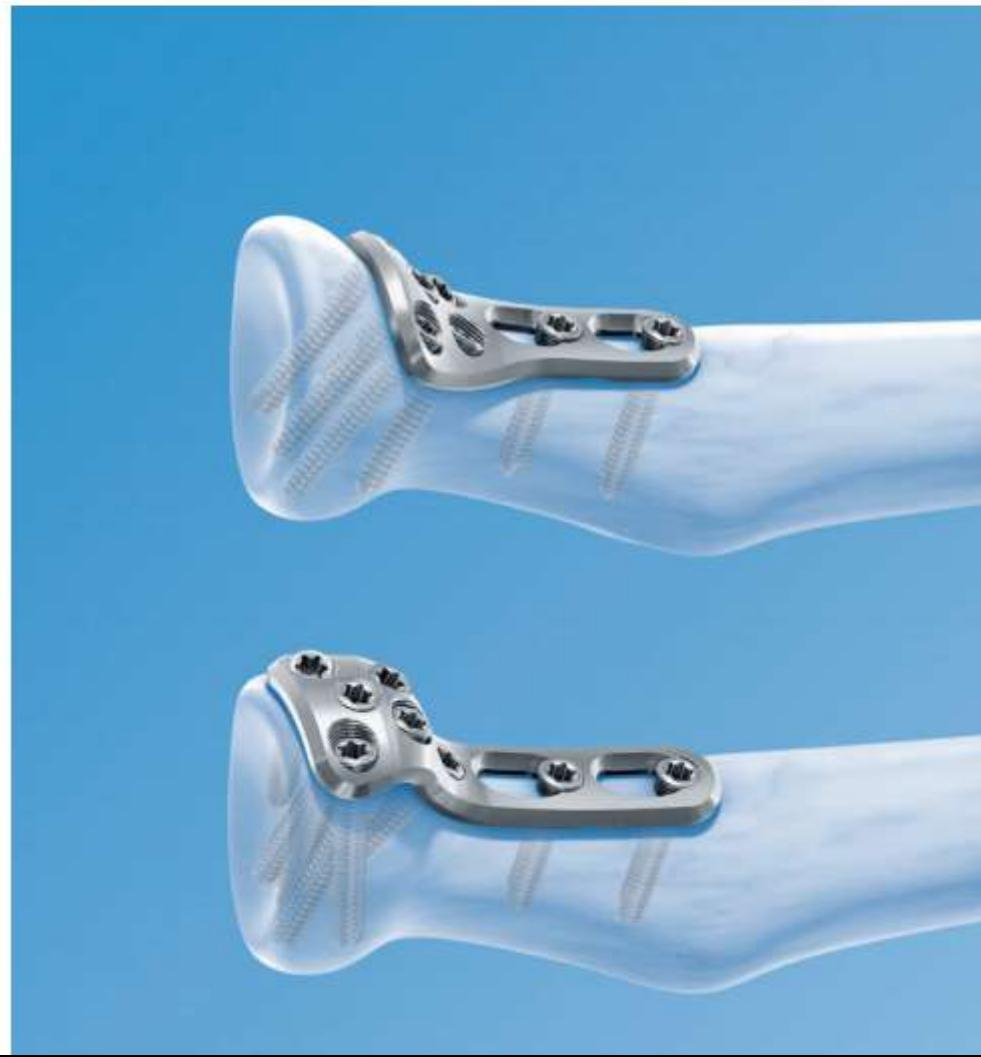  **SYNTHES**®

Instruments and implants
approved by the AO Foundation





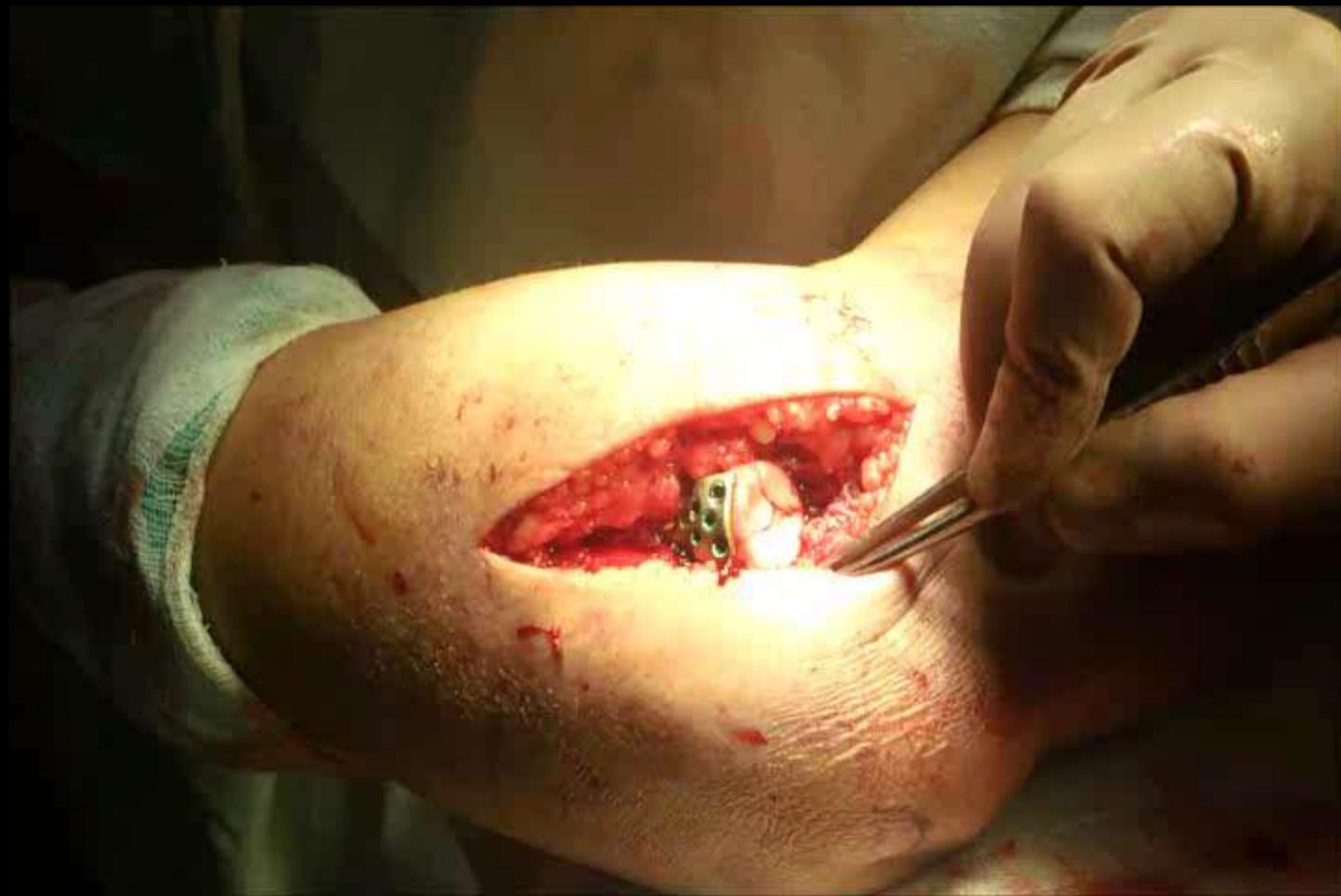

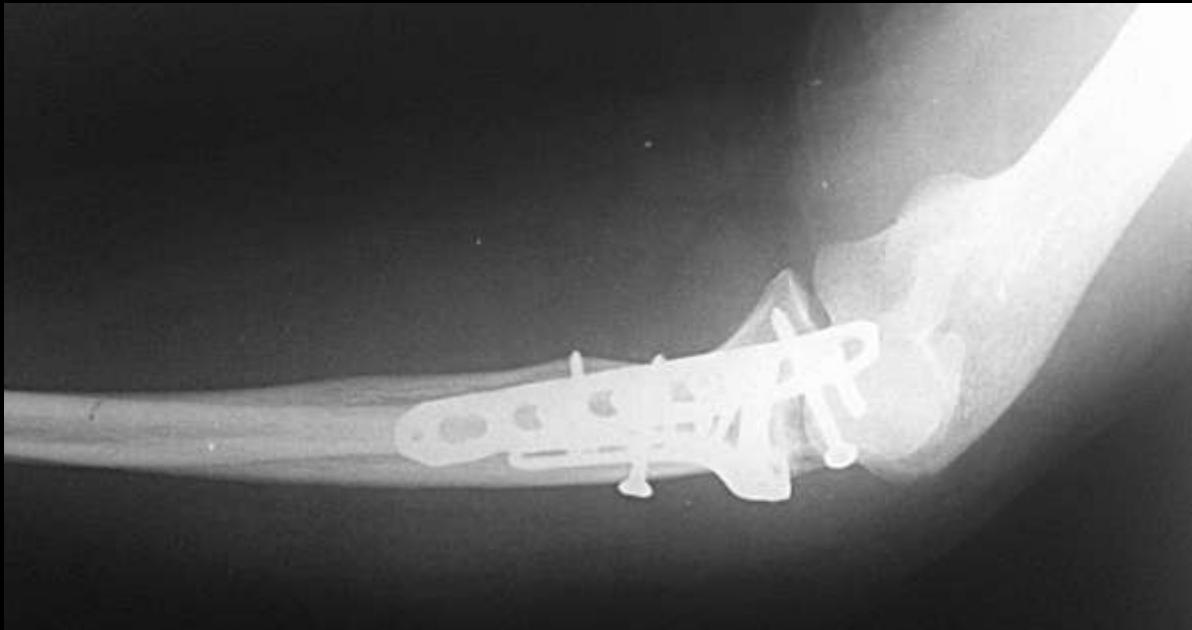

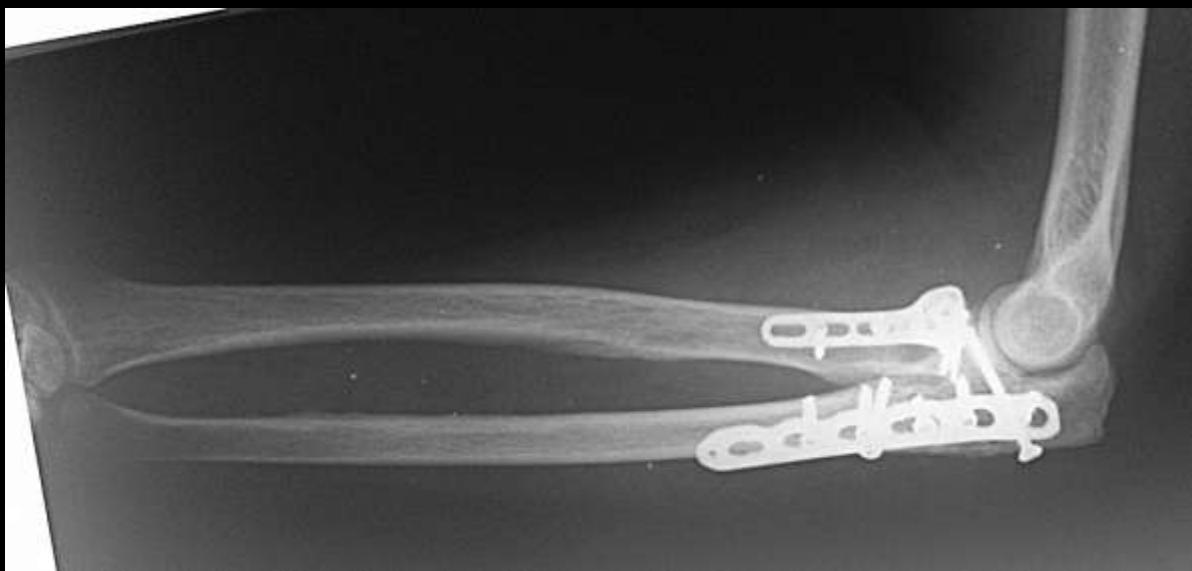

10-е сутки после операции

