

Neurovascular Injury Following Traumatic Posterior Shoulder Dislocation in an Adolescent Contact Athlete

A Case Report

Aaron J. Bois, MD, MSc, FRCSC, and Anne K. Dzus, MD, FRCSC

Investigation performed at the University of Saskatchewan, Saskatoon, Saskatchewan, Canada

The glenohumeral joint is the most mobile and one of the most frequently dislocated joints in the human body. Before skeletal maturity, shoulder dislocations are less frequent^{1,2}, and shoulder trauma more often results in fracture through the proximal humeral physis. In a recent epidemiologic study, Zacchilli and Owens³ found that shoulder dislocations follow a bimodal distribution, with 46.8% occurring in patients between fifteen and twenty-nine years of age; shoulder dislocations were less common in children under fifteen years of age. The majority of traumatic shoulder dislocations in all age groups are anterior dislocations. Approximately 10% of shoulder dislocations in children are posterior; this percentage is slightly higher than that reported in the adult population because of increased ligamentous laxity in children^{4,5}.

Neurovascular complications following simple shoulder dislocations are rare⁶. In a multicenter, five-year retrospective analysis of isolated shoulder and elbow dislocations, Sparks et al.⁷ found only nine axillary artery injuries (0.97%) in association with 931 shoulder dislocations. The reported incidence of isolated axillary nerve injury is between 0.3% and 6% of all brachial plexus injuries⁸; however, the true incidence following a shoulder dislocation is difficult to determine as subclinical injury to the axillary nerve may be present following dislocation⁹. Combined neurovascular injuries following shoulder dislocation are even more atypical and most often result from violent high-energy traction or blunt forces to the shoulder girdle as seen in scapulothoracic dissociation¹⁰.

The occurrence of neurovascular injuries following shoulder dislocation in the pediatric population is uncommon. We are aware of only one case of isolated vascular injury¹¹ and one case of isolated axillary nerve injury¹² in pediatric patients following a simple shoulder dislocation. To our knowledge, ours is the first case report of a combined neurovascular injury

of the upper limb following a shoulder dislocation in the pediatric population, and also the first report of such an injury occurring following a posterior shoulder dislocation. Our goal is to increase awareness for those treating pediatric trauma patients, which may lead to earlier detection and management of this injury. The parents of the patient were informed that data concerning the case would be submitted for publication, and they consented verbally.

Case Report

A twelve-year-old right-handed adolescent boy was playing hockey when he was checked from behind into the boards, which resulted in a left shoulder injury. His arm position at the time of impact is unknown. However, he did recall having his arm pinned against the boards, which caused a direct impact on the anterior aspect of the shoulder. The opponent continued to check him from behind while his arm remained pinned against the boards, which created a compression-traction-type combined injury pattern to the shoulder girdle. He recalled experiencing a pop, as though his shoulder had "come out of joint," followed by the sensation of the joint spontaneously reducing when he fell to the ice.

The patient presented to the hospital with pain and numbness of the left shoulder and hand ten hours postinjury. On examination, there was swelling and bruising anteriorly in the left axillary region (Fig. 1). The radial pulse was absent; however, the hand was well perfused with normal capillary refill to all digits. Neurologic examination revealed diminished motor and sensory function of the left axillary nerve and diminished sensory function in the hand for the radial and median nerve distribution.

Radiographs of the shoulder revealed a reduced glenohumeral joint with a soft-tissue density within the axillary

Disclosure: None of the authors received payments or services, either directly or indirectly (i.e., via his or her institution), from a third party in support of any aspect of this work. None of the authors, or their institution(s), have had any financial relationship, in the thirty-six months prior to submission of this work, with any entity in the biomedical arena that could be perceived to influence or have the potential to influence what is written in this work. Also, no author has had any other relationships, or has engaged in any other activities, that could be perceived to influence or have the potential to influence what is written in this work. The complete **Disclosures of Potential Conflicts of Interest** submitted by authors are always provided with the online version of the article.



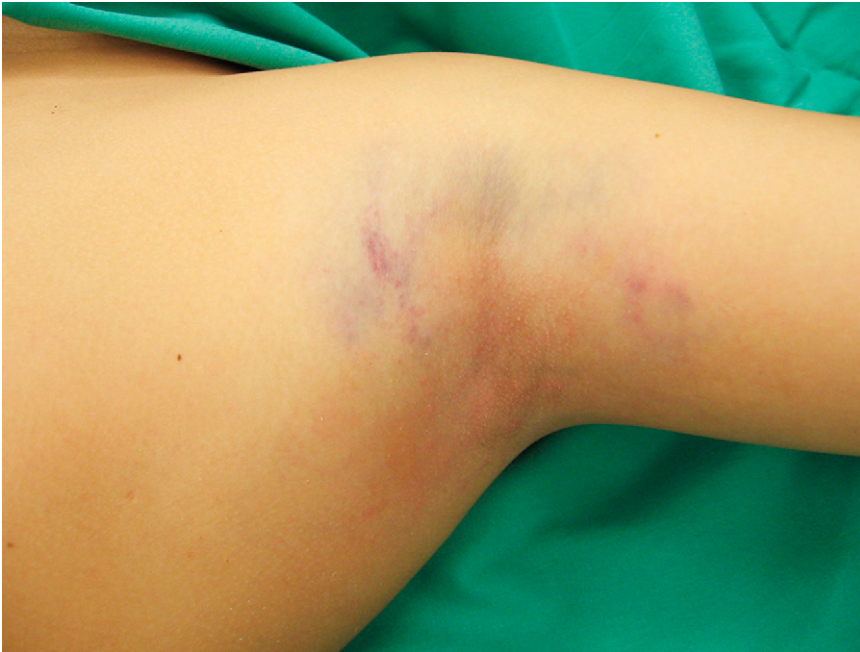

Fig. 1
Clinical photograph of the left shoulder shows ecchymosis and swelling within the axillary region (head at top, hand to the right of image).

region suggestive of a hematoma (Fig. 2). A three-dimensional computed tomography (CT) angiogram revealed a flow defect in the third part of the axillary artery with an associated avulsion of the posterior humeral circumflex artery (Fig. 3). The patient was brought to the operating room on an urgent

basis for vascular reconstruction and exploration of the brachial plexus.

Intraoperatively, an anterior approach was used to localize and follow the brachial artery proximally to the avulsed axillary artery, which was reconstructed with use of a reverse



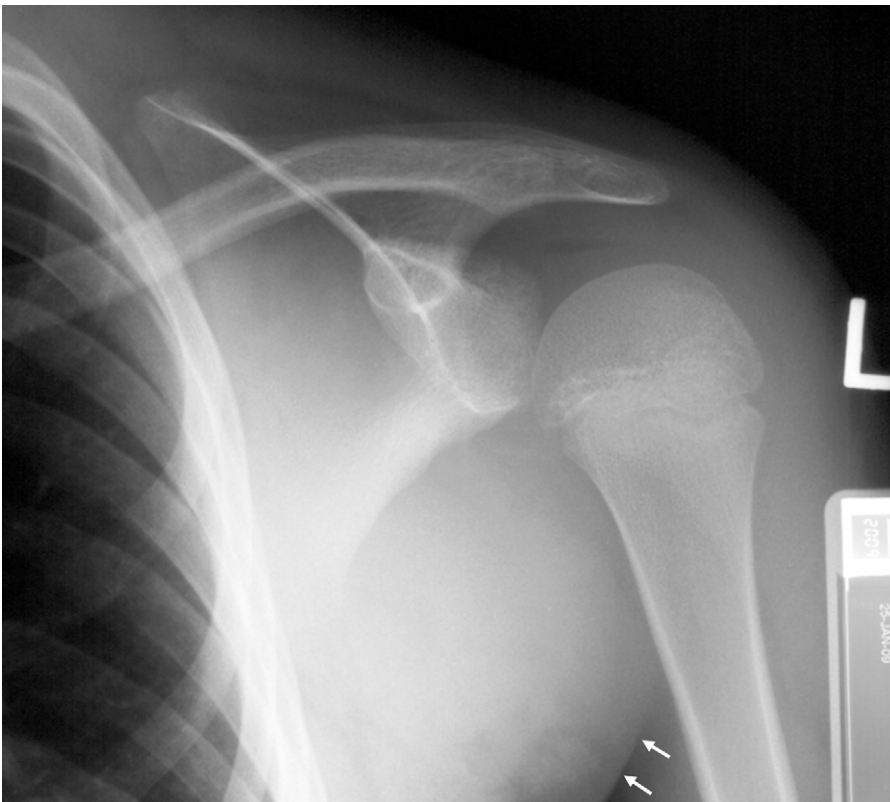

Fig. 2
Anteroposterior radiograph of the left shoulder reveals a soft-tissue radiodensity in the axillary region (arrows). The humeral head appears inferiorly subluxated.

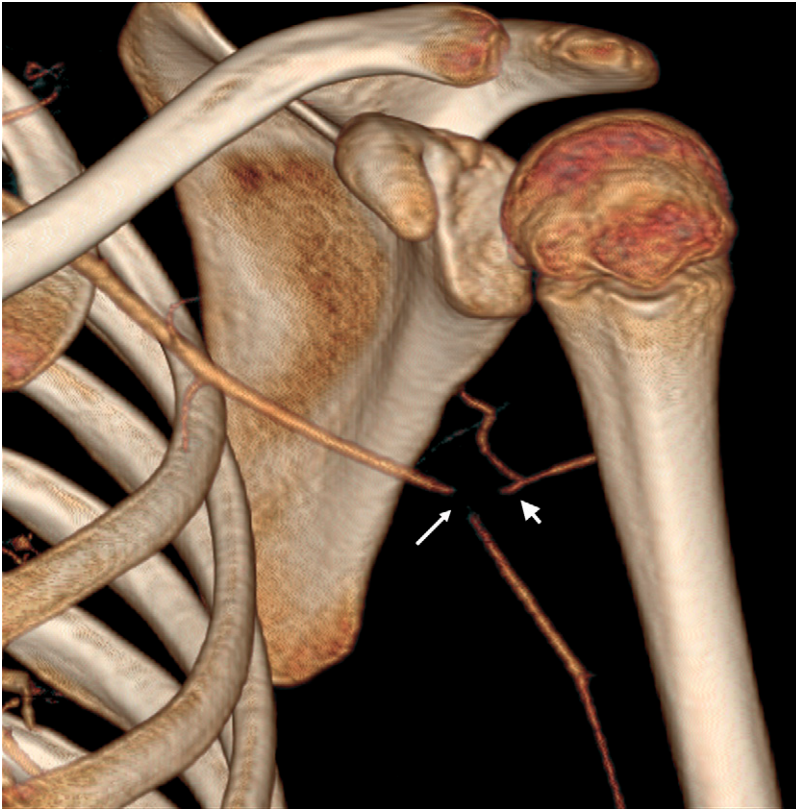

Fig. 3

Three-dimensional CT angiogram reveals a flow defect in the third part of the axillary artery (long arrow). There is also evidence of an avulsion of the posterior humeral circumflex artery from the axillary artery (short arrow). The humeral head appears posteriorly subluxated.

saphenous vein graft harvested from the ipsilateral thigh (Fig. 4). The posterior humeral circumflex artery was ligated. The axillary vein was intact. A strong radial pulse returned following vascular reconstruction. Following vascular repair, the infraclavicular region of the brachial plexus was explored in the zone of injury. The axillary nerve was avulsed from the posterior cord of the brachial plexus (Fig. 4) and appeared

elongated at its avulsed end, which is characteristic of a traction-type injury. The elongated portion was trimmed back from the zone of injury until a good fascicular pattern was identified, and it was sutured to the posterior cord in an end-to-side fashion. All other nerves were intact with a normal response to electrical stimulation, except for the musculocutaneous nerve, which was grossly intact but unresponsive

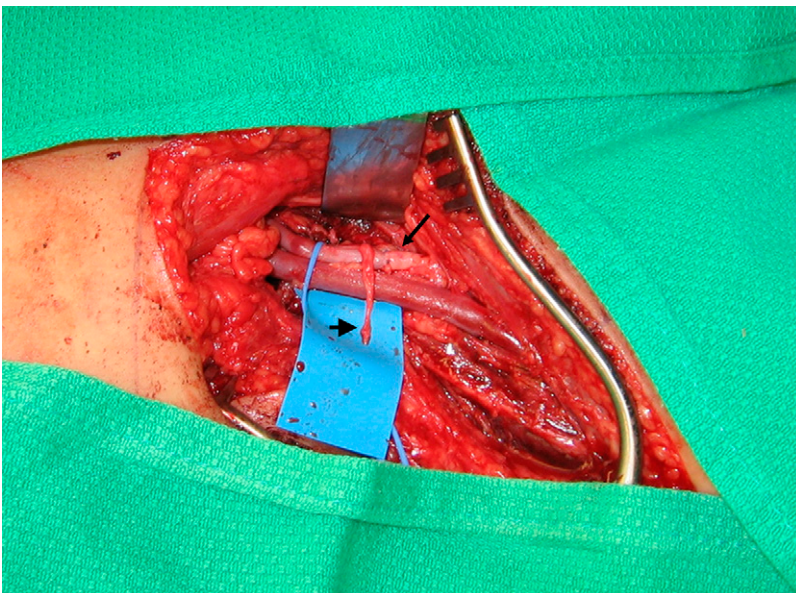

Fig. 4

Intraoperative photograph of the left axillary region (head at top, hand to the right of image). The axillary artery is shown following reconstruction with a reverse saphenous vein graft (long arrow), and the axillary nerve is avulsed from the posterior cord of the brachial plexus (short arrow).

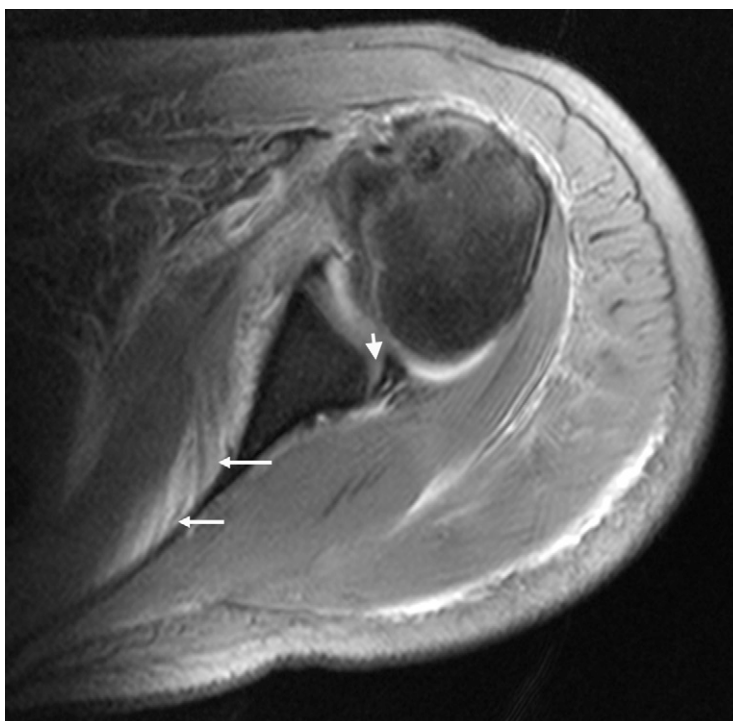

Fig. 5

Axial MRI (1.5-T, T2-weighted MEDIC) shows tears involving the subscapularis muscle origin (long arrows) and the posterior aspect of the labrum (short arrow). The humeral head is posteriorly subluxated.

to stimulation. Following neurovascular reconstruction, an intraoperative examination revealed a stable glenohumeral joint.

Magnetic resonance imaging (MRI) of the left shoulder and brachial plexus on postoperative day two revealed increased signal intensity of all muscles originating from the coracoid process, most evident in the short head of the biceps brachii and coracobrachialis muscles. This altered signal intensity is consistent with a strain-type injury pattern of these muscles. There was also partial avulsion of the subscapularis muscle from its origin on the scapular body and a partial subscapularis tendon tear in the region of the musculotendinous junction (Fig. 5). The glenohumeral joint showed changes consistent with a posterior labral tear with posterior subluxation of the humeral head. The results of the brachial plexus MRI were normal proximally, with no evidence of nerve root avulsion. The patient was discharged with a shoulder sling on postoperative day three.

Initial follow-up examination at two weeks revealed a normal radial pulse. There was full passive motion of the shoulder; however, active shoulder abduction was limited to 30° with Medical Research Council (MRC) grade-0 power (muscle grading from 0 to 5) evident within the left deltoid muscle. There was sensory loss over the axillary nerve distribution. The findings of the remainder of the neurologic examination were normal. All joints of the shoulder girdle were stable on examination. Neurophysiologic studies at three months postinjury were consistent with complete axonal loss of

the left axillary nerve and reduced motor recruitment of the infraspinatus muscle. Wasting of the left deltoid muscle was evident. With no clinical recovery of axillary nerve function over the subsequent three months, the axillary nerve was re-explored. With use of a posterior approach, a radial-to-axillary nerve transfer procedure was performed, whereby a motor branch of the radial nerve supplying the long head of the triceps muscle was transferred to the left axillary nerve close to its entry into the deltoid muscle.

At the time of follow-up at fifteen months after the original injury and nine months after the nerve transfer, there was persistent evidence of muscle atrophy involving the deltoid muscle and, to a lesser degree, within the infrascapular region. Passive and active motion of the left glenohumeral joint was nearly full and symmetric. There was MRC grade-4 power involving all three heads of the deltoid muscle, the triceps, and the external rotators of the left shoulder. The results of special tests targeting the subscapularis muscle were normal with the exception of a positive bear hug test (the hand of the affected side is placed on the contralateral shoulder, and the patient tries to resist the examiner's attempt to pull the hand up). Sensory loss over the axillary nerve distribution remained unchanged. The remainder of the findings of the examination were normal. Repeat radiographs of the left shoulder showed unremarkable findings. Repeat MRI of the left shoulder revealed deltoid muscle atrophy, teres minor muscle atrophy, and fatty infiltration of the deltoid muscle. The remainder of the previously described injuries to the muscular and capsulolabral structures

had resolved. According to the patient, he had returned to contact hockey and had not had any recurrent episodes of shoulder instability.

Discussion

Neurovascular injuries following simple shoulder dislocations are rare. Blunt trauma accounts for approximately 6% of all axillary artery injuries; simple shoulder dislocations account for less than 1% of these blunt injuries⁶. More than 90% of reported cases of vascular injury following shoulder dislocation occur in patients over the age of fifty, and with over 200 cases reported, we are aware of only one case reported in the pediatric population¹¹. Isolated axillary nerve injuries are also infrequent. We found only one case in the literature of an isolated axillary nerve injury in the pediatric age group following a simple shoulder dislocation¹². Across all age groups, we believe that ours is the first case report of a combined axillary artery injury and nerve avulsion following a simple shoulder dislocation.

The axillary artery is typically injured at its third segment as a result of its relatively fixed position by the circumflex humeral artery and the scapular artery. Arterial elasticity is decreased in the presence of atherosclerosis, which results in an increased risk of vascular injury following shoulder dislocation with increasing age¹³. Axillary artery injury should be considered when there is a history of shoulder dislocation, a reduction or loss in amplitude of the radial or brachial pulse, and the presence of an expanding axillary mass. Our patient presented with a perfused hand, which was likely due to the extensive collateral circulation around the shoulder. In addition, the radial pulse was absent, there was evidence of an expanding axillary hematoma, and the patient presented with limb ischemia. Baratta et al.¹¹ reported on a thirteen-year-old boy who had sustained a left axillary artery laceration following an anterior shoulder dislocation while wrestling. The patient underwent surgery in which a 3-cm thrombosed segment of the axillary artery was resected and was reconstructed with a reverse saphenous vein graft. The patient had complete shoulder motion and normal findings on a neurovascular examination at the three-year follow-up evaluation.

The axillary nerve is also susceptible to traction and compression injuries following shoulder dislocation as it has a relatively short excursion distance within the axilla. In addition, the axillary nerve is tethered to the deep surface of the deltoid muscle as it courses around the surgical neck of the proximal part of the humerus^{14,15}. Isolated axillary nerve injuries account for a small percentage of brachial plexus injuries, but they have been reported to occur between 19% and 55% of the time following anterior shoulder dislocation^{9,15-17}. Risk factors for axillary nerve injury following simple anterior shoulder dislocation include increased age, hematoma, and an associated fracture of the proximal part of the humerus⁹. The incidence of axillary nerve injury following posterior shoulder dislocation is unknown. Tyagi et al.¹² reported an isolated axillary nerve injury following a shoulder dislocation in a twelve-year-old boy

who was checked into the boards while playing hockey. Following six months of nonoperative management with no recovery of deltoid function, the axillary nerve was explored. The nerve was intact but surrounded by extensive scar tissue, and a neurolysis was performed. At the time of final follow-up at eighteen months, the deltoid had completely recovered to MRC grade-5 power.

The resulting deltoid muscle palsy that accompanies an axillary nerve injury considerably alters the stability and function of the shoulder and upper limb¹⁵. To obtain the best functional results, surgical exploration is recommended for patients with an axillary nerve injury that fails to improve in four to six months^{12,15}. Nerve transfer, or neurotization, can be performed for both preganglionic and postganglionic nerve injuries and involves the transfer of a functioning nerve of lesser importance to the more important denervated distal nerve¹⁸. A recent meta-analysis suggests that the results of nerve transfer to regain shoulder abduction may be superior to the results obtained with tendon transfer¹⁹. Neurotization procedures aimed at returning shoulder abduction have historically used single nerve transfer to the suprascapular nerve. More recent efforts combine these transfers with nerve transfers to the axillary nerve with use of the motor branch to the long head of the triceps muscle^{18,20-22}. Full recovery from an axillary nerve injury due to dislocation or fracture occurs 85% to 100% of the time with nonoperative management, and these cases likely reflect a lesser severity of neural injury. In our case, spontaneous recovery was less likely to occur despite efforts made with an end-to-side primary reconstruction because the axillary nerve had been avulsed from the posterior cord of the brachial plexus. Our patient underwent a nerve transfer procedure at six months after the original injury, with use of the motor branch to the long head of the triceps muscle, and had MRC grade-4 power of the deltoid at the fifteen-month follow-up examination. The residual external rotation weakness in our patient was likely the result of teres minor muscle dysfunction, which often accompanies proximal injury to the axillary nerve.

Combined injuries to neurovascular structures around the shoulder typically result from high-energy trauma as seen in scapulothoracic dissociation (SD), which is characterized as a complete disruption of the scapulothoracic articulation with lateral scapular displacement and intact skin leading to a spectrum of musculoskeletal, neurologic, and vascular injuries^{10,23}. SD is a rare traumatic injury most commonly found in adults, with only a few reports in the pediatric age group²⁴⁻²⁷. In the case reported here, our initial clinical impression was that the patient experienced a subtype of SD, as suggested radiographically by the combined neurovascular injury and laterally displaced scapula. However, the severity of neurovascular injury alone does not warrant a diagnosis of SD, and our patient did not meet all the diagnostic criteria for SD¹⁰. Our patient's mechanism of injury involved a combination of anterior compressive forces and longitudinal-traction forces. A posteriorly directed force of the humeral head would account for the posterior labral tear. The combined compressive and tractional

forces would account for tears within the associated muscles of the conjoint tendon and subscapularis musculotendinous unit as well as avulsions of the axillary artery and nerve.

In children, the viscoelastic nature of their soft tissues and immature skeleton may provide protection from neurovascular and osseous injuries resulting from blunt trauma. However, our patient experienced both neurovascular and musculoskeletal injuries following a relatively low-energy shoulder injury. The majority of neurovascular injuries following shoulder dislocation in the literature have involved patients fifty years of age or older. Such injuries should be considered in children who present with neurovascular compromise following blunt shoulder trauma. ■

NOTE: The authors thank Dr. D. Leswick, musculoskeletal radiologist at the University of Saskatchewan, for his interpretation of the medical imaging used in this article. They also acknowledge Dr. A. R. Harrop, pediatric plastic surgeon at the University of Calgary, for providing detailed medical records that were necessary for the preparation of this case report.

Aaron J. Bois, MD, MSc, FRCSC
Anne K. Dzus, MD, FRCSC
Division of Orthopaedic Surgery,
Department of Surgery, University of Saskatchewan,
Royal University Hospital, 103 Hospital Drive,
Saskatoon, SK S7N 0W8, Canada.
E-mail address for A.J. Bois: ajb157@mail.usask.ca.
E-mail address for A.K. Dzus: anne.dzus@usask.ca

References

- Bishop JY, Flatow EL. Pediatric shoulder trauma. *Clin Orthop Relat Res*. 2005;432:41-8.
- Good CR, MacGillivray JD. Traumatic shoulder dislocation in the adolescent athlete: advances in surgical treatment. *Curr Opin Pediatr*. 2005;17:25-9.
- Zacchilli MA, Owens BD. Epidemiology of shoulder dislocations presenting to emergency departments in the United States. *J Bone Joint Surg Am*. 2010;92:542-9.
- Deitch J, Mehlman CT, Foad SL, Obbehat A, Mallory M. Traumatic anterior shoulder dislocation in adolescents. *Am J Sports Med*. 2003;31:758-63.
- Lawton RL, Choudhury S, Mansat P, Cofield RH, Stans AA. Pediatric shoulder instability: presentation, findings, treatment, and outcomes. *J Pediatr Orthop*. 2002;22:52-61.
- Kelley SP, Hinsche AF, Hossain JF. Axillary artery transection following anterior shoulder dislocation: classical presentation and current concepts. *Injury*. 2004;35:1128-32.
- Sparks SR, DeLaRosa J, Bergan JJ, Hoyt DB, Owens EL. Arterial injury in uncomplicated upper extremity dislocations. *Ann Vasc Surg*. 2000;14:110-3.
- Petrucchi FS, Morelli A, Raimondi PL. Axillary nerve injuries—21 cases treated by nerve graft and neurolysis. *J Hand Surg Am*. 1982;7:271-8.
- Visser CP, Coene LN, Brand R, Tavy DL. The incidence of nerve injury in anterior dislocation of the shoulder and its influence on functional recovery. A prospective clinical and EMG study. *J Bone Joint Surg Br*. 1999;81:679-85.
- Althausen PL, Lee MA, Finkemeier CG. Scapulothoracic dissociation: diagnosis and treatment. *Clin Orthop Relat Res*. 2003;416:237-44.
- Baratta JB, Lim V, Mastromonaco E, Edillon EL. Axillary artery disruption secondary to anterior dislocation of the shoulder. *J Trauma*. 1983;23:1009-11.
- Tyagi A, Drake J, Midha R, Kestle J. Axillary nerve injuries in children. *Pediatr Neurosurg*. 2000;32:226-9.
- Gates JD, Knox JB. Axillary artery injuries secondary to anterior dislocation of the shoulder. *J Trauma*. 1995;39:581-3.
- Milton GW. The mechanism of circumflex and other nerve injuries in dislocation of the shoulder and the possible mechanism of nerve injuries during reduction of dislocation. *Aust N Z J Surg*. 1953;23:25-30.
- Safran MR. Nerve injury about the shoulder in athletes, part 1: supraclavicular nerve and axillary nerve. *Am J Sports Med*. 2004;32:803-19.
- Blom S, Dahlbäck LO. Nerve injuries in dislocations of the shoulder joint and fractures of the neck of the humerus. A clinical and electromyographical study. *Acta Chir Scand*. 1970;136:461-6.
- Toolanen G, Hildingsson C, Hedlund T, Knibestöl M, Oberg L. Early complications after anterior dislocation of the shoulder in patients over 40 years. An ultrasonographic and electromyographic study. *Acta Orthop Scand*. 1993;64:549-52.
- Samardžić M, Rasulić L, Grujić D, Milčić B. Results of nerve transfers to the musculocutaneous and axillary nerves. *Neurosurgery*. 2000;46:93-103.
- Merrell GA, Barrie KA, Katz DL, Wolfe SW. Results of nerve transfer techniques for restoration of shoulder and elbow function in the context of a meta-analysis of the English literature. *J Hand Surg Am*. 2001;26:303-14.
- Witoonchart K, Leechavengvongs S, Uerpaiojkit C, Thuvasethakul P, Wongnopsuwan V. Nerve transfer to deltoid muscle using the nerve to the long head of the triceps, part I: an anatomic feasibility study. *J Hand Surg Am*. 2003;28:628-32.
- Leechavengvongs S, Witoonchart K, Uerpaiojkit C, Thuvasethakul P. Nerve transfer to deltoid muscle using the nerve to the long head of the triceps, part II: a report of 7 cases. *J Hand Surg Am*. 2003;28:633-8.
- Bertelli JA, Kechele PR, Santos MA, Duarte H, Ghizoni MF. Axillary nerve repair by triceps motor branch transfer through an axillary access: anatomical basis and clinical results. *J Neurosurg*. 2007;107:370-7.
- Oreck SL, Burgess A, Levine AM. Traumatic lateral displacement of the scapula: a radiographic sign of neurovascular disruption. *J Bone Joint Surg Am*. 1984;66:758-63.
- An HS, Vonderbrink JP, Ebraheim NA, Shiple F, Jackson WT. Open scapulothoracic dissociation with intact neurovascular status in a child. *J Orthop Trauma*. 1988;2:36-8.
- Morris CS, Lloyd T. Case report 642: traumatic scapulothoracic dissociation in a child. *Skeletal Radiol*. 1990;19:607-8.
- Zelle BA, Pape HC, Gerich TG, Garapati R, Ceylan B, Krettek C. Functional outcome following scapulothoracic dissociation. *J Bone Joint Surg Am*. 2004;86:2-8.
- Lovejoy J, Ganey TM, Ogden JA. Scapulothoracic dissociation secondary to major shoulder trauma. *J Pediatr Orthop B*. 2009;18:131-4.